1. Il candidato elenchi e descriva brevemente le tecniche di chirurgia refrattiva

This image shows a single sheet of white paper with horizontal blue or grey ruling lines. The lines are evenly spaced and run across the width of the page. There are approximately 20 lines visible. The paper appears to be a standard notebook page.

- 

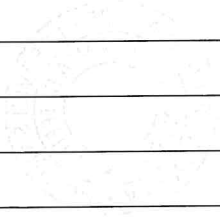

[illegible]

Adhe Jh

PO

—

-
- This image shows a single sheet of white paper with horizontal blue or grey ruling lines. The lines are evenly spaced and run across the width of the page. There are approximately 20 lines visible. The paper appears to be a standard notebook page.

- 

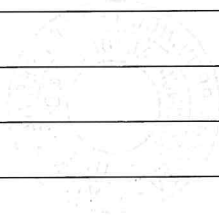

This image shows a single sheet of white paper with horizontal blue or grey ruling lines. The lines are evenly spaced and run across the width of the page. On the left side, there is a faint, circular embossed seal or watermark, which appears to contain some text or a logo, though it is too light to read clearly. The paper has a slightly textured appearance.

Trento, 30 settembre 2025

Handwritten signature: *[Signature]*

- [illegible]

-
- This image shows a single sheet of white paper with horizontal blue or grey ruling lines. The lines are evenly spaced and run across the width of the page. There are approximately 20 lines visible. The paper appears to be a standard notebook page.



Handwritten signatures and a circular stamp.

PROVA PRATICA N. 1

Il candidato descriva quali esami effettuare durante la valutazione ortottica ed eventuale trattamento da applicare in paziente con sospetta paralisi monolaterale di un muscolo extraoculare.

This image shows a single sheet of white paper with horizontal blue or grey ruling lines. The lines are evenly spaced and run across the width of the page. There are no margins, text, or other markings on the paper.



Trento, 30 settembre 2025

Il candidato indichi la procedura diagnostica e l'eventuale trattamento ortottico da applicare ad un paziente di cinque anni inviato dal reparto di pediatria per sospetta presenza di nistagmo associato a esodeviiazione.

This image shows a single sheet of white paper with horizontal blue or grey ruling lines. The lines are evenly spaced and run across the width of the page. There are no margins, text, or other markings on the paper.



This image shows a single sheet of white paper with horizontal blue or grey ruling lines. The lines are evenly spaced and run across the width of the page. There are no margins, text, or other markings on the paper.

